TRAPEZIUS MUSCLE



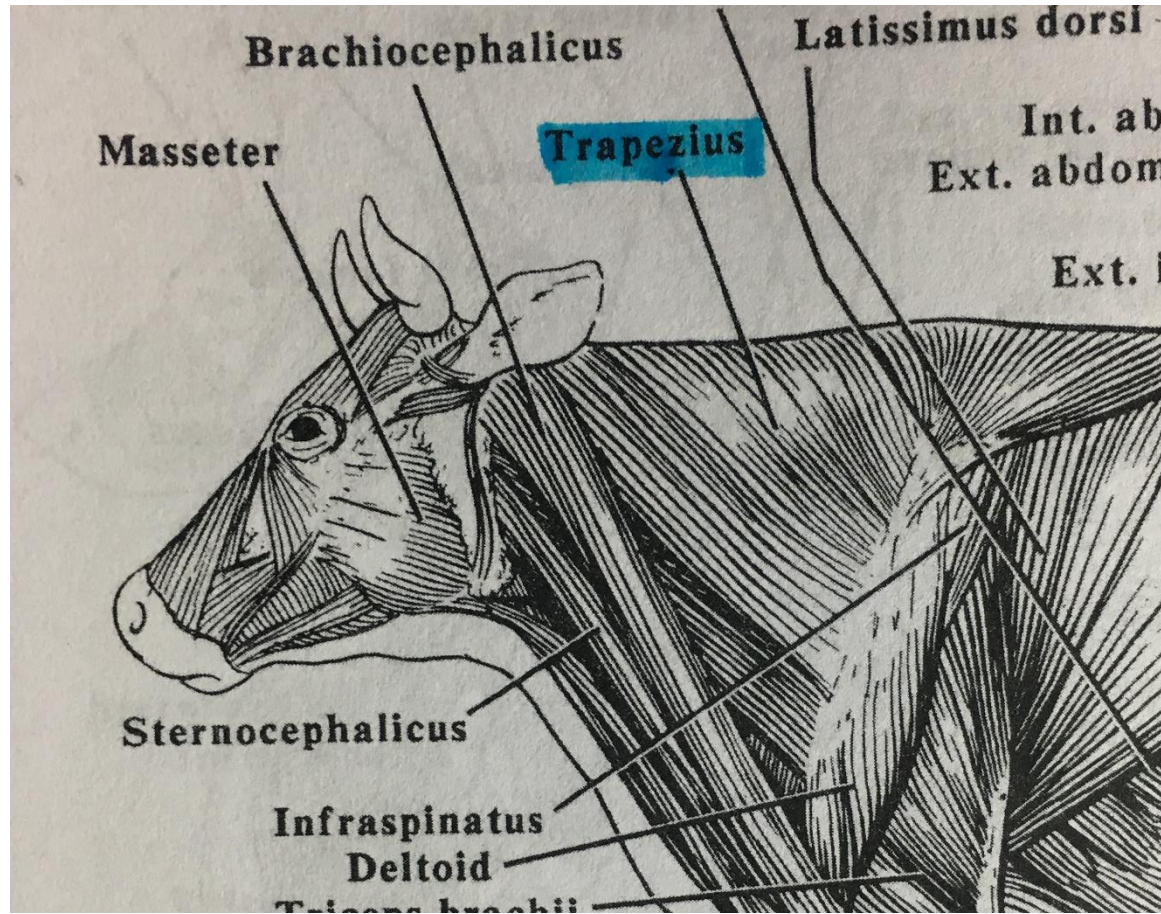

CEPHALIC VEIN



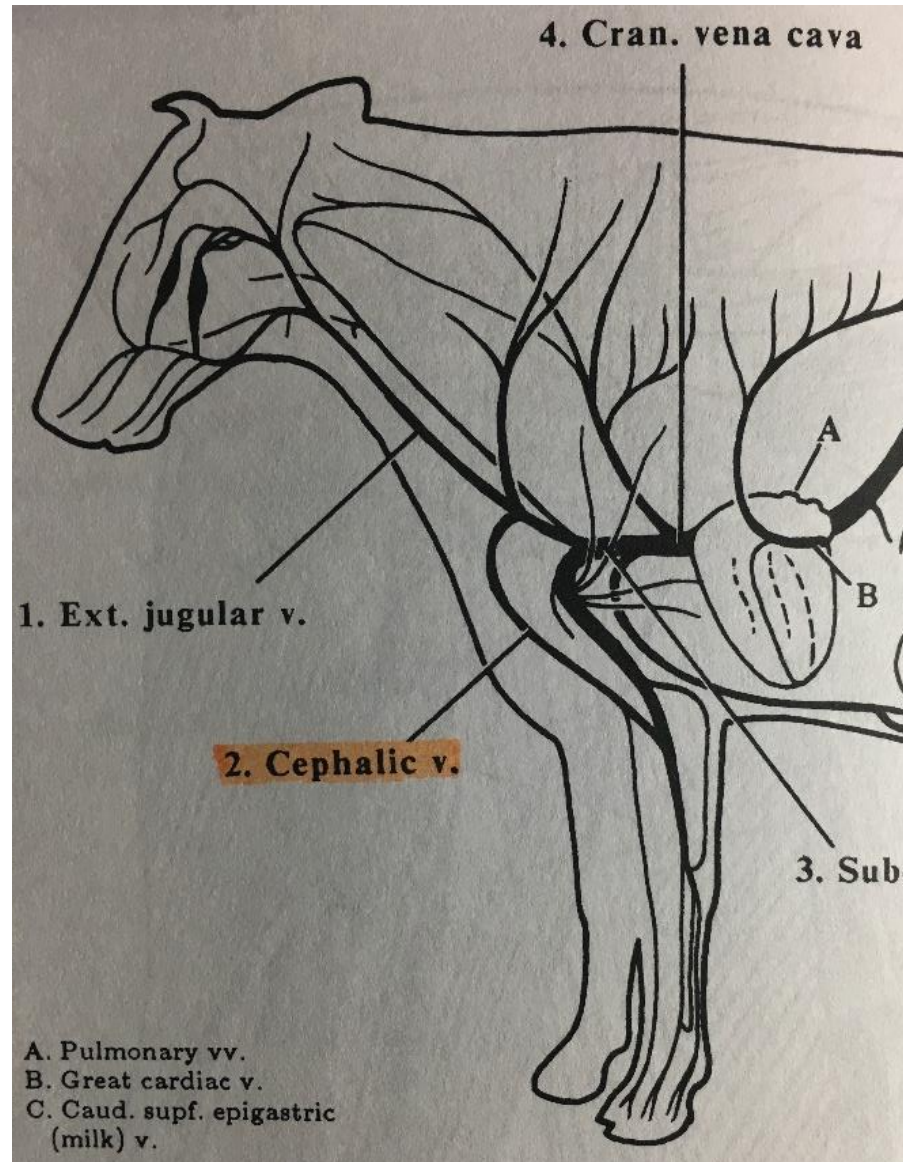

DORSAL COMMON DIGITAL VEIN & CRANIAL BRANCH OF LATERAL SAPHENOUS VEIN



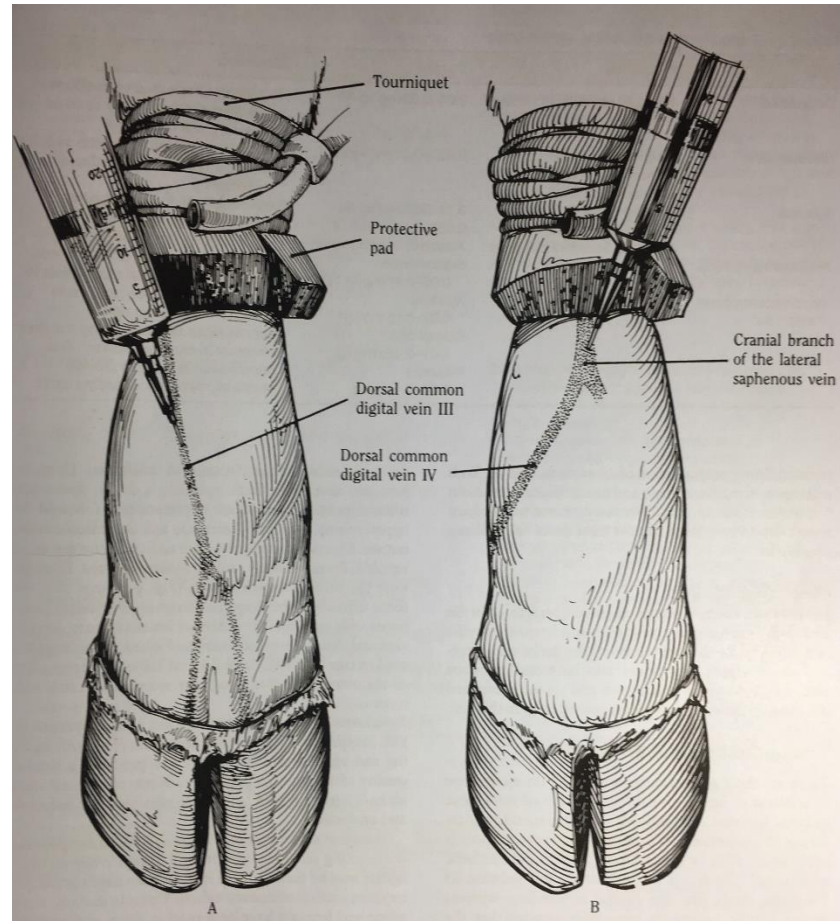

C1 AND C2 VERTEBRAE



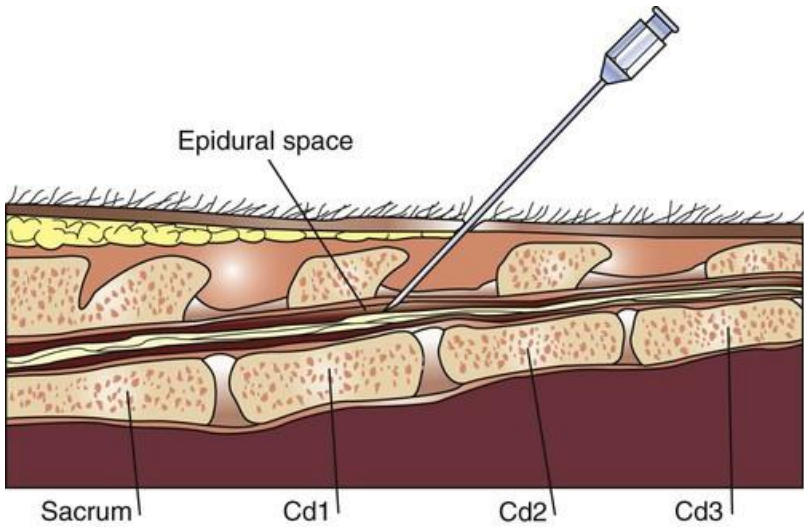

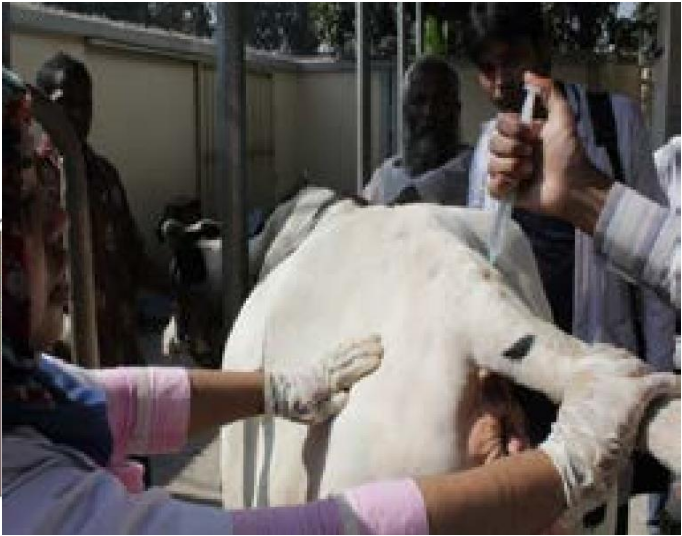

L1, L2 & L4 VERTEBRAE & LOCATION OF NERVES



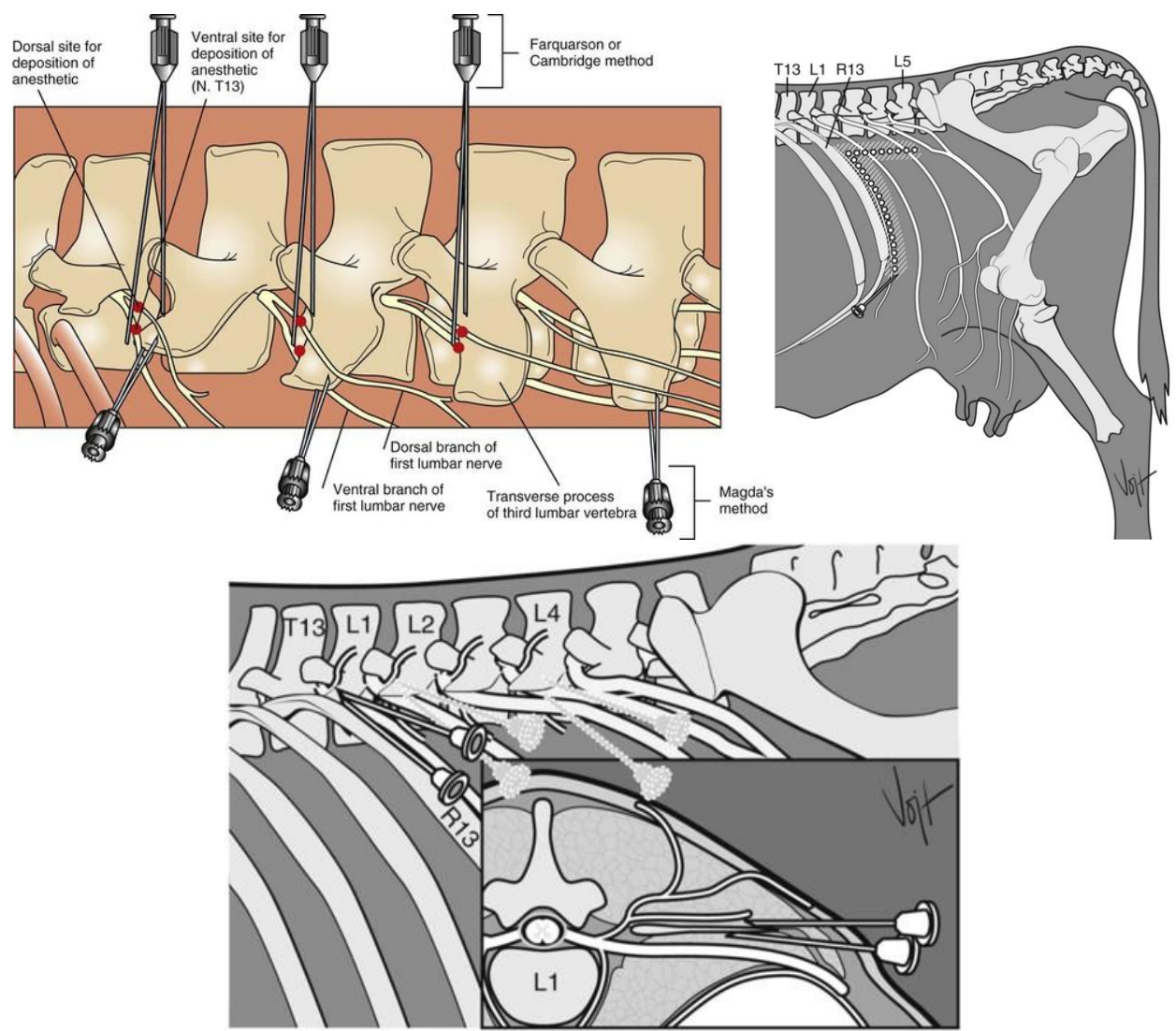

ZYGOMATIC ARCH



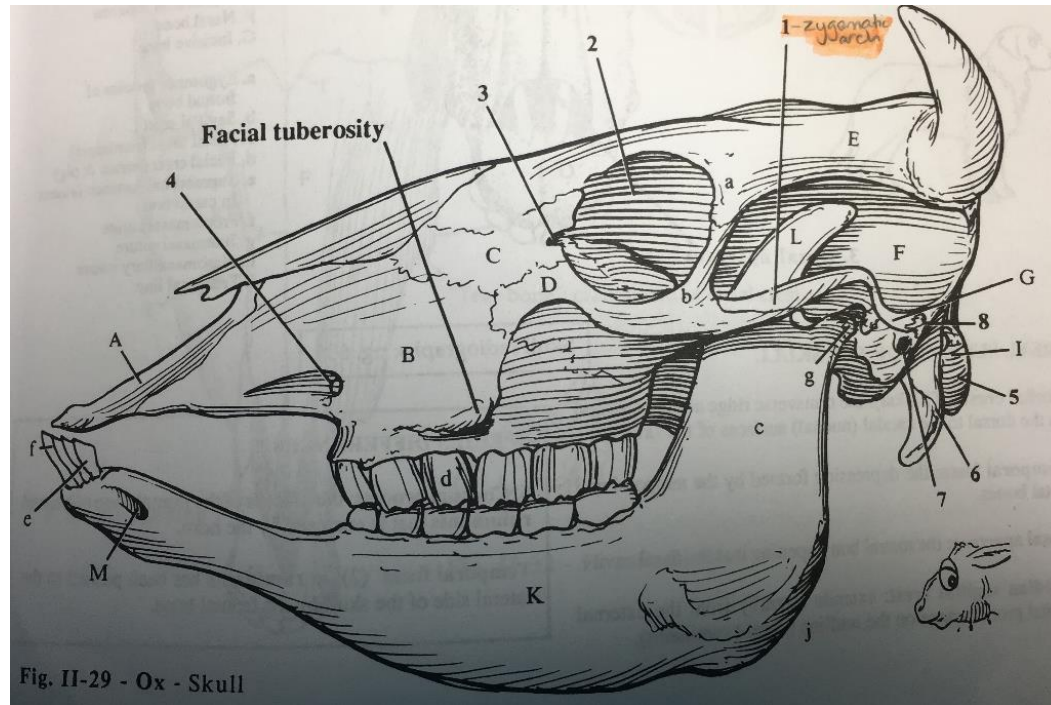

AURICULOPALPEBRAL NERVE



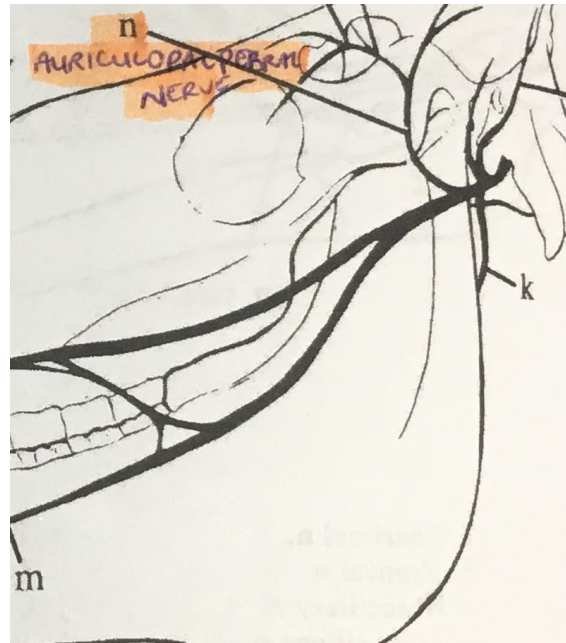

CORNIAL BRANCH OF LACRIMAL NERVE

