A



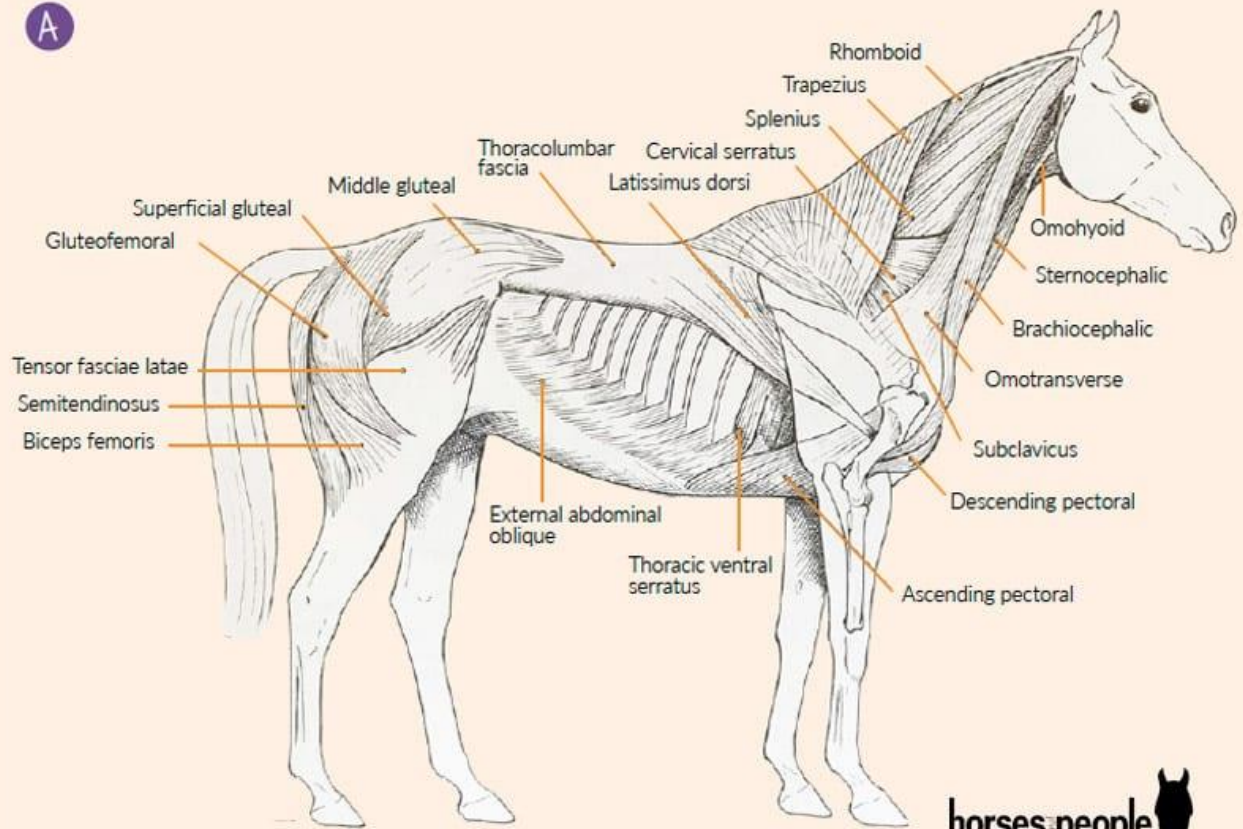

IMAGES A & B: Superficial muscles of the neck and trunk. Adapted from Physical Therapy and Massage for the Horse by Jean-Marie Denoix & Jean-Pierre Pailloux.

horsespeople
magazine

Superficial layer

Brachiocephalic
Splenius

Omotransverse
Subclavicus
Trapezius
Triceps brachii

Latissimus dorsi

Mid. gluteal

Gluteal fascia

Sup. gluteal
Gluteofemoral

Semitendinosus

Semimembranosus